#### **Research Article**

## Hepatoprotective Activity of *Boerhavia Diffusa Linn.* (Nyctaginaceae) against Ibuprofen Induced Hepatotoxicity in *Wistar Albino* Rats

#### A. Jayavelu<sup>1</sup>, A. Natarajan<sup>1</sup>, S. Sundaresan<sup>2</sup>, K. Devi<sup>3</sup>, \*B. Senthil kumar<sup>2</sup>

- 1. PG & Research Department of Zoology, C. Abdul Hakeem College, Melvisharam-632 509, Tamil Nadu, India.
- 2. Department of Zoology, Thiruvalluvar University, Serkkadu, Vellore-632 001, Tamil Nadu, India.
- 3. Department of Zoology, DKM College for Women, Vellore-632 001, Tamil Nadu, India.

#### ABSTRACT

The present study was designed to evaluate the hepatoprotective activity of different parts of *Boerhavia* diffusa Linn. (Nyctaginaceae) such as root and aerial parts against ibuprofen (IB) induced hepatotoxicity in Wistar albino rats. Boerhavia diffusa L. is one of the well known folklore medicinal plants. The administration of ibuprofen (500mg/kg. b. wt.) produced significant changes in the normal hepatic cells, resulting in the formation of gastric lesions, centrilobular necrosis, vacuolization, and hepatomegaly. The adverse effect of ibuprofen was reflected in the levels of biochemical parameters of liver marker enzymes such as ALT, AST, ALP, and bilirubin. The activities of natural antioxidant enzymes like superoxide dismutase (SOD), catalase (CAT), glutathione peroxidase (GPx), and Glutathione-S-transferase (GST) were decreased significantly. The methanol extract (85%) of the root and aerial part of Boerhavia diffusa L. (500 mg/kg. b. wt.) produced remarkable changes in affected hepatic cell architecture and restored nearly normal structure and functions of hepatic cells. Similarly the different parts of the Boerhavia diffusa L. (500 mg/kg. b. wt.) restored the altered biochemical parameters of liver marker enzymes close to normal control levels. The observed results show the root of Boerhavia diffusa L. possesses more hepatoprotective efficacy than the aerial part of the same plant. The results suggest that the hydro alcoholic (15:85%) extract of Boerhavia diffusa L. possesses significant potential effect as a hepatoprotective agent.

Keywords: Boerhavia diffusa, hepato protective, hepatotoxicity, ibuprofen, wistar albino rats.

Received 22 Feb 2013Received in revised form 10 April 2013Accepted 12 April 2013

\*Address for correspondence: Dr. B. Senthil Kumar Professor and Head, Department of Zoology, Thiruvalluvar University, Serkkadu, Vellore – 632 001, Tamilnadu, India. E-mail: senthil\_cahc@yahoo.co.in

#### **INTRODUCTION**

Liver is one of the most complex internal organs in the body. It plays an important role in the maintenance of the internal environment through its multiple and diverse functions. It is involved in the intermediary metabolism of proteins, fats, carbohydrates and foreign bodies and is responsible for the synthesis of a number of plasma proteins. It also plays an important role in the production of various enzymes and the formation and excretion of bile. It acts as a storehouse of proteins, glycogen, various vitamins and minerals. Hence, any injury to it or impairment of its function has grave influence on the health of the affected person. Liver disease is still a worldwide health problem. Although viral infection is one of the main reasons of hepatic injury. drug excessive xenobiotics. therapy, environmental pollutants and chronic alcohol ingestion can also cause severe liver Hepatotoxicity is a common injury. undesirable finding following overdosing with non-steroidal anti-inflammatory drugs (NSAIDs) [1]. It can be present with widely varying severity and histopathological type of hepatic damages, which depend on the mode of action: direct hepatotoxicity inducing necrosis, paracetamol; biliarv

toxicity inducing cholestasis. alphanaphthylisothiocyanate (ANIT), ibuprofen; steatosis, tetracyclins, hypertrophia, hyperplasia, hepatitis, etc. [2]. Ibuprofen [2-(4-isobutylphenyl) propionic acid] is a nonsteroidal antiinflammatory drug (NSAID) of the 2-aryl propionic acid family [3, 4]. Ibuprofen is commonly prescribed for the treatment of fever, inflammation, and pain [5]. It is commonly known to produce hepatotoxicity, inducing cholestatic hepatitis [1]. Besides, ibuprofen was also found to be most active in impairing gluconeogenesis from lactate, and in impairing albumin synthesis in vitro [6]. Lower dose of ibuprofen also induces more histopathological lesions in rats' liver than chlorpromazine, paracetamol and other [2]. In this context, ibuprofen was used in the present study to induce hepatotoxicity in rats as a representative toxin of the class of NSAIDs.

Ibuprofen is primarily metabolized by oxidation in the liver and the major metabolites are 2-hydroxy ibuprofen and 2carboxy ibuprofen [7]. A wide range of possible side effects associated with the use of ibuprofen, including gastrointestinal intolerance, cardiovascular toxicity, renal toxicity and hepatotoxicity have been reported. The ibuprofen toxicity has been reviewed extensively in reference [8].

Researchers are now focusing their attention on identifying and validating plant derived substances for the treatment of various diseases [9]. Interestingly, it is estimated that more than 25% of modern medicines are directely or indirectly derived from plants. Boerhaavia diffusa L. (Nyctaginaceae), commonly known as 'Punarnava' in the Indian system of medicine, is a perennial creeper found throughout the waste lands of India. The plant which is reputed to be diuretic and laxative is given for the treatment of anasarca, ascites and jaundice [10]. The plants of Boerhaavia diffusa L. had been found to have diuretic, anti inflammatory, fibrinolytic, nephrotic syndrome and anticonvulsant activities [11-13]. It also reported the hepatoprotective activity of the aerial part of the plants. It is of importance to note that the inhibition of CYT P450 2E1 and antioxidant actions seem to be the common mechanism of action of herbal drugs. This plant was known to possess various medicinal properties like free radical scavenging activity, hypoglycemic and antidiabetic and hepatoprotective activity. A large number of compounds have been isolated from the roots of *B. diffusa* L.namely punarnavine,  $\beta$ -sitosterol,  $\beta$ -D glucoside tetracosanoic, hexacosanoic, stearic, palmitic, arachidonic acid, hentriacontance, ursolic acid and punarnava-voside.

## **MATERIALS AND METHODS**

## Plant Material and Plant extract preparation

Boerhavia diffusa L. were collected from Thengal in Vellore district of Tamilnadu. India in the month of March 2010 during the early hours of the days. The plant was identified and authenticated bv the department of Botany, CAHC, Melvisharam, Tamil Nadu. The root and aerial part of the plants were separated, shade dried and powdered in a micro - pulveriser and subjected to soxhlet extraction, using a hydroalcohloic (85% methanol) solvent at a temperature of 70°C. The concentrated crude extract was lyophilized into powder and was preserved in an airtight container in a deep freezer until the time of use.

## Animals

Thirty six albino rats were used in this study. *Wistar albino* rats weighing 175-225g in the present studies were procured from the animal house of C.Abdul Hakeem College, Melvisharam, Tamil Nadu, India. The animals were housed in a clean and well ventilated experimental unit of animal house in polypropylene cages with sterile inert husk materials as bedding. All the animals were kept under standard environmental condition at  $25\pm2^{\circ}C$  (12h light/12h dark cycle at room temperature) and maintained on commercial pellet diet, supplied by "HINDUSTAN LEVER" Limited Mumbai. under the trade name "Gold Mohar" Feeds, water was provided *ad libitum*. Experimental protocols and procedures with respect to the animals employed in this study were approved by the Animal Ethics Committee of C. Abdul Hakeem College, Melvisharam, Tamil Nadu, India. The rats were kept in animal house for ten days before starting the experiments.

In this study, Silymarin (25 mg/Kg b. wt.) was used as a standard, against ibuprofen induced acute hepatic damage in *Wistar albino* rats. It was undertaken to determine the hepatoprotective activities of the methanol extract of root and methanol extract of aerial part of *Boerhavia diffusa* Linn. in an animal model. In addition, to find the levels of liver marker enzymes, histopathological studies were done to prove their efficacy of preventive and curative role against ibuprofen toxicity *in vivo*.

## Experimental design

Ibuprofen (IB) was obtained from Indian Pharmaceutical Company (IPCA) Mumbai. The animals were divided into six groups consisting of six animals each for different experiments.

**Group I** rats which served as normal control received commercial feed and distilled water,

**Group II** (intoxicated group) administrated orally by gavage, with a single dose of ibuprofen (500 mg/kg b. wt.) dissolved in water (37<sup>o</sup> C).

**Group III** was given IB with single dose (500 mg/kg, b. wt.) followed by sylimarine (Standard) commercial drug (25 mg/kg, b. wt.) for 30 days.

**Group IV** were intoxicated with IB (500 mg/kg b. wt.) followed by the methanol extract of the root of *Boerhavia diffusa* (500 mg/kg b. wt.) for 30 days.

**Group V** were intoxicated with IB (500 mg/kg b. wt.) followed by the methanol extract of the aerial part of *Boerhavia diffusa* (500 mg/kg b. wt.) for 30 days.

#### Induction of Liver damage

Liver damage was induced by the administration of ibuprofen orally with single dose (500mg/kg body weight) in rats. After the completion of experimental course of therapy the rats were fasted over night and blood samples were collected by cervical dislocation under light ether anesthesia. Serum samples were used for the determination of various parameters.

#### Preparation of hepatic homogenate

The liver was quickly removed, part of the liver perfused immediately with ice-cold saline (0.9% NaCl), Portion of the liver was then homogenized in chilled sodium phosphate buffer (0.1M, pH 7.4) using a Potter Elvehjehm Teflon homogenizer

(Yamato L.S. G. L.H-21, Japan). The homogenate thus obtained was centrifuged in a cooling centrifuge at 12,000 rpm for 30 min at  $4^{0}$ C to obtain a post-mitochondrial supernatant (PMS), which was used for evaluation of liver endogenous antioxidant enzymes at  $4^{0}$ C.

#### Assessment of hepatoprotective activity

Hepatic enzymes, AST and ALT were used as the biochemical markers of the hepatic damage and were assayed by the method as given in reference [14]. ALP activity was measured using the method as given in reference [15], and serum bilirubin was estimated by the method as given in reference [16], to assess the acute hepatic damage caused by ibuprofen.

#### Antioxidant Enzyme Assay:

The activity of superoxide dismutase (SOD) was measured by the modified method as in reference [17]. Catalase (CAT) activity was measured in liver homogenates by the method as given in reference [18]. Glutathione peroxidase (GPx) activity was assayed according to the method described as given in reference [19], and the activity of Glutathione- S-transferase was estimated by the method as given in reference [20].

#### Statistical analysis

Data were expressed as mean  $\pm$  standard deviation (SD) and analyzed using one-way analysis of variance (ANOVA), followed by Scheffe post hoc test. The data were analyzed with SPSS version 16 software (SPSS Inc., Chicago, USA). Statistical significance of difference was accepted at the p-values of less than 0.05.

#### RESULTS

Ibuprofen, (NSAID) is widely used as an analgesic and antipyretic [21]. It is known to be the cause of hepatotoxicity in experimental animals and human at high dosages. It is metabolized in the liver to extractable glucuronide and sulphate conjugates. However, hepatotoxicity of ibuprofen has been attributed to the formation of toxic metabolites. Over dose of ibuprofen leads mitochondrial to dysfunction followed by acute hepatic necrosis. All these events culminate in and morphological functional changes leading to loss of integrity of cell membranes which is evidenced by the rise in levels of serum marker enzymes. This occurs because

of hepato cellular damage due to the reduced activity of the antioxidant enzymes and disturbance of  $Ca^2$  + homeostasis [22].

# Effect of *Boerhavia diffusa* on various biochemical parameters

Experiments were carried out to obtain definite proof of hepatoprotectivity of Boerhavia diffusa L. in wistar albino rats. An experimental liver damage was induced by ibuprofen at the single dose of 500 mg/kg body weight. Phytochemical analysis showed of various that presence chemical compounds such as alkaloids, flavonoids, steroids, terpinoids, safonine, and so on [23]. Blood and liver samples were collected. Blood samples were analyzed biochemically and the levels of ALT, AST, ALP and bilirubin evaluated. A portion of the liver sample was used to study the levels of antioxidant enzymes i.e SOD, CAT, GPx and GST and another portion of the liver tissue was used to study the histopathology of hepatic cells and their protective levels.

Liver marker enzymes such as ALT, AST, ALP, and bilirubin are considered to be very sensitive and reliable for measuring hepatotoxicity as well as hepato protective effect of various compounds. Hepatic necrosis induced by ibuprofen usually associated with elevated levels of liver marker enzymes is due to the cellular leakage and loss of functional integrity of the cell membrane in liver [14].

In the present study, there was no significant difference in the serum liver marker enzymes between normal and silymarin control groups. But, a hike was seen in the levels of ALT and AST, ALP and bilirubin in Ibuprofen induced group (78.18%, 81.29%, 81.02% and 95.16% (Table 1) when compared to the normal group. Toxicity of ibuprofen was reduced by *Boerhavia diffusa L.* Hence, the elevated levels of the liver marker enzymes ALT and AST, ALP and bilirubin were restored near to the normal control group by both the methanol extract of root of Boerhavia diffusa (36.47%, 49.72%, 39.90%, and 42.97%) and methanol extract of aerial part of Boerhavia diffusa 38.63%. (36.21%, 47.86%, 42.14%) respectively (Table 1).

The status of antioxidant enzymes i.e SOD, CAT, GPx and GST were measured in the hepatic tissue of various experimental groups. Among them, no difference was seen in the percentage of liver antioxidant enzymes between normal and silymarin control group animals. The administration of ibuprofen decreased the levels of the above mentioned antioxidant enzymes significantly by 65.86%, 55.18%, 40.70%, and 44.68% in this group than in normal group (Table 2). The methanol extract of root of Boerhavia *diffusa* L. elevated the decreased levels of the antioxidant enzymes i.e SOD, catalase, GPx and GST (155.90%, 114.53%, 52.04%, and 69.07%) and the methanol extract of aerial part of Boerhavia diffusa also elevated the decreased levels of SOD, CAT, GPx, and GST (143.30%, 112.07%, 44.60%, and 55.61%) respectively (**Table 2**). Histopathological findings (Figure: 1) (Fig. A): Shows normal hepatic cell architecture. (Fig. B) Ibuprofen intoxicated group: Shows abnormal cell architecture and centrilobular necrosis. (Fig. **C**) Silymarin treated liver shows nearly normal cell architecture. (Fig. D) Boerhavia diffusa root extract restored normal cell architecture. (Fig. F) Boerhavia diffusa aerial part treated liver shows reappeared cells and brought nearly normal cell architecture.

## DISCUSSION

The present studies revealed that the roots of Boerhavia diffusa L. possessed marked hepatoprotective activity against ibuprofen induced hepatotoxicity than the aerial part of the plant. Due to the absence of reliable hepatoprotective drugs in the allopathic medicines, many of the natural plant products were used in therapy of different diseases [24, 25]. Different parts of the plant were used in the treatment of cancer, dyspepsia, jaundice. inflammation, spleenomegale, abdominal pain and as an anti-stress agent [13]. Many of the tribal people in India have been using the root of the Boerhavia diffusa L. in the treatment of liver disorders [26].

In this study, ibuprofen was used as a tool to catalyze the hepatotoxicity in *Wistar albino* rat. Various theories have been proposed for the mechanism by which ibuprofen damages the liver [27]. It was reported to cause changes in the architecture of the hepatic cell, cell permeability and to create ionic imbalance resulting in increased intracellular calcium concentration. Consequently, mitochondrial activity was inhibited, leading to the death of hepatic cells [28].

Ibuprofen has been used as a drug to induce the hepatotoxicity in the experimental animals. This drug caused per oxidative degeneration in the adipose tissue resulting in the fatty change and infiltration of the hepatocytes. Hike of the liver marker enzymes exhibit the cellular leakage and loss of functional integrity of the cell membrane [29]. The hike of serum bilirubin shows the severity of jaundice. Administration of the methanol extract of *Boerhavia diffusa* showed significant hepatoprotective effect.

Liver marker enzymes such as ALT, AST, ALP, and bilirubin are considered to be very sensitive and reliable for measuring hepatotoxicity as well as hepato protective effect of various compounds. Hepatic necrosis induced by ibuprofen is usually associated with elevated levels of liver marker enzymes which is due to the cellular leakage and loss of functional integrity of the cell membrane in liver [14]. The administration of 500 mg/Kg b. wt. of methanol root and aerial part (separately) extract of *Boerhavia diffusa* revealed significant reduction in the elevated levels of liver marker enzymes. This shows the hepatoprotective effect of *Boerhavia diffusa*. It also shows that the hike of antioxidant enzymes i.e SOD, CAT, GPx and GST in the ibuprofen administrated groups increased after the administration of the plant extract. These results proved the potential hepato protective effect of the root and aerial part (separate) of Boerhavia diffusa. The root of the plant possesses more hepatoprotective efficacy than the aerial parts. In addition, these extracts are efficient in the activity of scavenging free radicals. The above mentioned extracts brought down IB induced damage in cells to the normal cell architecture in the liver of ibuprofen intoxicated rats.

Table 1: Activity levels of serum Alanine transaminase (ALT), Aspartate transaminase (AST), Alkaline Phosphate (ALP), and Bilirubin in normal, Ibuprofen intoxicated and plant extracts treated rats

	Parameters in the serum					
Groups	ALT (IU/l/min/mg protein)	AST (IU/l/min/mg protein)	ALP (IU/l/min/mg protein)	Bilirubin (mg/dl)		
Group-I (NaCl-normal control)	58.23±1.15	71.23±0.58	81.41±1.36	0.62±.0.081		
Group-II (IB+Silymarin control)	60.14±1.33 <sup>b</sup>	72.57±1.10 <sup>b</sup>	83.01±1.54 <sup>b</sup>	0.67±1.05 <sup>b</sup>		
% of change (Normal vs Silymarin )	-42.04	-30.05	-43.67	-44.62		
Group-III IB Control (500mg/kg)	103.76±1.05ª	152.52±2.17ª	147.37±1.43ª	1.21±1.41ª		
% of change (Normal vs IB) Group –IV	+78.18	+81.29	+81.02	+95.16		
IB+Bd (root- 500mg/kg)	65.91±1.58 <sup>b</sup>	76.68±1.73 <sup>b</sup>	88.56±1.57 <sup>b</sup>	0.69±1.92 <sup>b</sup>		
% of Changes IB vs Bd (root)	-36.47	-49.72	-39.90	-42.97		
Group –V IB+Bd (aerial part 500mg/kg)	66.18±1.49 <sup>b</sup>	79.52±1.24 <sup>b</sup>	90.43±1.71 <sup>b</sup>	0.70±1.15 <sup>b</sup>		
% of Changes IB vs Bd (aerial part)	-36.21	-47.86	-38.63	-42.14		

Values are mean  $\pm$  S.D., n = 6. 'a'; p < 0.05 compared with normal control. 'b' p < 0.05 compared with IB intoxicated. + or – indicates the changes of percentage.

	Parameters in the liver				
Groups	SOD (mg/dl)	CAT (mg/dl)	GPX (mg/dl)	GST (mg/dl)	
Group-I (NaCl-normal control)	3.72±1.15	92.24±1.18	11.57±1.69	7.25±1.54	
Group-II (IB+Silymarin control)	3.51±1.31 <sup>b</sup>	90.15±1.71 <sup>b</sup>	11.19±1.28 <sup>b</sup>	7.02±1.32 <sup>b</sup>	
% of change (Silymarin vs Normal)	+176.37	+118.06	+63.11	+75.06	
Group-III IB Control (500mg/kg)	$1.27 \pm 1.15^{a}$	41.34±1.72ª	6.86±1.36ª	4.01±1.41ª	
% of change (IB vs Normal)	-65.86	-55.18	-40.70	-44.68	
Group –IV IB + Bd (root-500mg/kg)	3.25±1.72 <sup>b</sup>	88.69±1.32 <sup>b</sup>	10.43±1.96 <sup>b</sup>	6.78±1.58 <sup>b</sup>	
% of Changes IB vs Bd (root)	+155.90	+114.53	+52.04	+69.07	
Group –V IB + Bd (aerial part - 500mg/kg)	3.09±2.25 <sup>b</sup>	87.67±1.52 <sup>b</sup>	9.92±1.64 <sup>b</sup>	6.24±1.11 <sup>b</sup>	
% of Changes IB vs Bd (aerial part)	+143.30	+112.07	+44.60	+55.61	

Table 2: Levels of SOD, CAT, GPX	and GST in the liver	homogenate of the normal,				
Ibuprofen intoxicated and plant extracts treated rats						

Values are mean  $\pm$  S.D., n = 6. 'a'- p < 0.05 compare with normal control. 'b'- p < 0.05 compare with IB intoxicated. 'P' denotes statistical significance.

#### Figure: 1 Histopathological plates Fig. A: Control: Shows Normal architecture

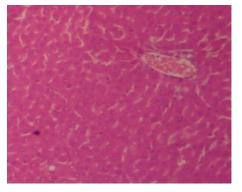

Fig. B: Ibuprofen intoxicated cell: Shows abnormal cell architecture, centrilobular necrosis

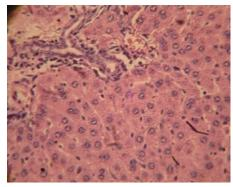

Fig. C: Ibuprofen + Sylimarin treated: Shows nearly normal cell architecture

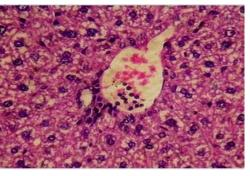

Fig. D: Ibuprofen (500mg/kg b.wt.) intoxicated+ *Boerhavia diffusa* root (500 mg/kg b. wt.): Shows nearly Normal cell architecture

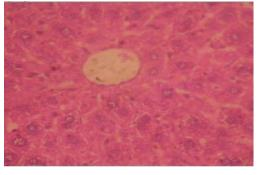

Fig – E: Ibuprofen (500mg/kg b.wt.) + *Boerhavia diffusa* aerial part (500 mg/kg b. wt.): Shows Re appeared cell architecture

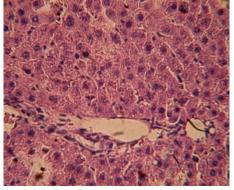

#### CONCLUSION

The experimental results suggest that the plant Boerhavia diffusa is а hepatoprotectant. The different active components are found in *Bd*, which may be responsible for the actual hepatoprotectivity. The present study suggested that the Boerhavia diffusa has a preventive and curative effect in Ibuprofen induced hepatotoxicity in albino rats. From the above study, we can conclude that this plant has medicinal properties. However, further investigations and analysis are required in order to establish the active compounds which are responsible for the hepatoprotectivity.

#### REFERENCES

- 1. Manov I, Motanis H, Frumin I, Iancu T. Hepatotoxicity of anti-inflammatory and analgesic drugs: ultrastructural aspects. Acta Pharmacol. Sin. 2006: 27: 259–272.
- Schoonen WG, Kloks CP, Ploemen JP, Smit MJ, Zandberg P, Horbach GJ, Mellema JR, Thijssen-Vanzuylen C, Tas AC, van Nesselrooij JH, Vogels JT. Uniform procedure of (1) H NMR analysis of rat urine and toxicometabonomics Part II: comparison of NMR profiles for classification of hepatotoxicity. Toxicol. Sci. 2007; 98: 286–297.
- 3. Browne GS, Nelson C, Nguyen T, Ellis BA, Day RO, Williams KM. Stereoselective and substrate-dependent inhibition of hepatic mitochondrial b-oxidation and oxidative phosphorylation by the non-steroidal antiinflammatory drugs Ibuprofen, Flurbiprofen, and Ketorolac. Biochem Pharmacol 1999; 57: 837–44.
- 4. Hamman MA, Thompson GA, Hall SD. Regioselective and stereoselective metabolism of ibuprofen by human

cytochrome P450 2C. Biochem. Pharmacol. 1997; 54: 33–41.

- 5. Schettler T, Paris S, Pellett M, Kidner S, Wilkinson D. Comparative pharmacokinetics of two fast-dissolving oral Ibuprofen formulations and a regular-release Ibuprofen tablet in healthy volunteers. Clin Drug Investig 2001; 21: 73–8.
- 6. Castell JV, Larrauri A, Gómez-Lechón M.J. A study of the relative hepatotoxicity in vitro of the non-steroidal anti-inflammatory drugs ibuprofen, flurbiprofen and butibufen. Xenobiotica. 1988; 18: 737–745.
- 7. Vangiessen GJ, Kaisser DG. Ibuprofen entantiomers in biological specimens. J. Pharm. Sci. 1975; 64: 798–801.
- 8. Halpern SM, Fitzpalrick R, Volans GN. Ibuprofen toxicity. A review of adverse reactions and overdose. Adverse Drug React. Toxicol. Rev. 1993; 12 (2): 107–128.
- 9. Bhalla TN, Gupta MB Bhargava KP. Antiinflammatory activity of *Boerhaavia diffizsa L. Journal of Research in Indian Medicine.* 1971; 6(1): 11 15.
- 10. Chopra RN, Nayar SL, Chopra IC. *Glossary of Indian Medicinal Plants.* C.S.I.R., New Delhi, India. 1956.
- 11. Satyavati GV, Raina MK, Sharma M. *Medicinal Plants o1' India 1.* Indian Council of Medicinal Research,New Delhi. 1976.
- Jain GK, Khanna NM. Punarnavoside: A new antifibrinolytic agent from *Boerhaavia d!lJusa L. Indian Journal (~[" Chemistry* 28 (B). 25000; 163 166.
- 13. Chakraborti KK, Handa SS. Antihepatotoxic activity of Boerhaavia diffusa, Indian drugs. 1989; 27: 13, 161–166.
- 14. Reitman S, Frankel S. (1957). A colorimetric method for the determination of serum oxaloacetic and glutmic pyruvate transaminase. *American J Clinical Pathol.* 28:56-63.
- 15. King EJ, Amstrong AR, (1934). Determination of serum and bile phosphatase activity. *Canada J Med. Assoc.* 3:376.
- 16. Mally E, Evelyn K. The determination of bilirubin with the photoelectric colorimeter. *J.Biol. Chem.* 1937; 199: 481-485.
- 17. Kakkar P, Das B, Viswanathan PN. A modified spectophotometric assay of SOD. *Ind.J. Biochem.Biophy.* 1984; 21: 130-132.
- Bonaventura J, Schroeder WA, Fang S. Human erythrocyte catalase: an improved method of isolation and a reevaluation of reported properties. Archives of Biochemistry and Biophysics. 1972; 150: 606-617.

- 19. Mohandas J, Marshall JJ, Duggin GG, Horvath JS, Tiller D. Differential distribution of glutathione and glutathione related enzymes in rabbit kidney: possible interactions in analgesic neuropathy. Cancer Res. 1984; 44: 5086–5091.
- 20. Habig WH, Pabst MJ, Jokoby WB. Glutathione-S-transferase: the first enzymatic step in mercapturic acid formation. J. Biol. Chem. 1974: 249, 7130– 7139.
- Davies NM, Clinical pharmacokinetics of ibuprofen. The first 30 years. Clinc. Pharmacokinet. 1998; 34 (2), 101–154.
- 22. Recknagel RO, Glende Jr EA, Dolak JA, Waller RL, Pharmacol. Ther. 1989; 43,135.
- 23. Lami N, Kadota S, Kikuchi T, Momose Y. Constituents of the roots of *Boerhaa6ia diffusa* L. III. Identification of a Ca channel antagonistic compound from the methanol extract, Chemical and Pharmacological Bulletin. 1991; 39 (6), 1551–1555.
- 24. Ogungbe IV, Lawal AO. The protective effect of ethanolic extracts of garlic and ascorbic acid on cadmium-induced oxidative stress. J. Biol. Sci. 2008; 8 (1): 181–185.

- 25. Olaleye MT, Akinmoladun AC, Ogunboye AA, Akindahunsi A.A. Antioxidant activity and hepatoprotective property of leaf extracts of Boerhaavia diffusa Linn against acetaminophen-induced liver damage in rats. Food Chem. Toxicol. 2010; 48: 2200– 2205.
- Venkatalakshmi P, Eazhisai Vallabi D, Netaji S. Hepatoprotective Activity of *Boerhavia diffusa* against Paracetamol induced toxicity in rats. J. Chem. Pharm. Res. 2011; 3(6):229-232.
- 27. Teoh NC, Farrell GC. Hepatotoxicity associated with non-steroidal antiinflammatory drugs, Clin. Liver Dis. 2003; 401-413.
- 28. Saraf S, Dixit VK, Tripathi SC, Patnaik GK. Antihepatotoxic activity of *Cassia occidentalis*. International Journal of Pharmacognosy.1994; 32(2), 38-183.
- 29. Sarawat B, Visen PK, Patnaik GK, Dhawan BN. Anticholestic effect of picroliv, active hepatoprotective principle of *Picrorhiza kurrooa*, against carbon tetrachloride induced cholestasis. Ind. J. Exp. Biol. 1993; 31:316-318.