The Safety of Viscum album I. in a Murine Model: A Reproductive Toxicity Study

Ricardo Ghelman^{1,6,7*}, Mirlene Cecília Soares Pinho Cernach², Marcia Marcelino de Souza Ishigai³, Jorge Kioshi Hosomi², Manuel de Jesus Simões³, Luiz Kulay Junior¹, João Vitor da Costa Batista⁴, Catharina Delebinski⁵, Georg Seifert⁵, Mary Uchiyama Nakamura¹

¹Department of Obstetrics, Federal University of São Paulo, São Paulo, Brazil
²Department of Morphology and Genetics, Federal University of São Paulo, São Paulo, Brazil
³Metabolomics Laboratory, Federal University of São Paulo, Rio de Janeiro, Brazil
⁴Multidisciplinary Laboratory of Pharmaceutical Sciences, Federal University of Rio de Janeiro, Rio de Janeiro, Brazil
⁵Department of Pediatrics, Charité Universitätsmedizin, Berlin, Germany
⁶Department of Surgery, Brazilian Academic Consortium for Integrative Health, São Paulo, Brazil

⁷Department of Medicine, University of São Paulo, São Paulo, Brazil

Research Article

Received: 02-Jan-2023, Manuscript No. JPPS-23-85156; Editor assigned: 05-Jan-2023, Pre QC No. JPPS-23-85156 (PQ); Reviewed: 19-Jan-2023, QC No. JPPS-23-85156; Revised: 26-Jan-2023, Manuscript No. JPPS-23-85156 (R); Published: 03-Feb-2023, DOI: 10.4172/2320-1215.12.1.001 *For Correspondence:

Ricardo Ghelman, Department of Obstetrics, University of São Paulo, São Paulo, Brazil

E-mail:ricardoghelman@cabsin.org.br Citation: Ghelman R, et al. The Safety of Viscum album I. in a Murine Model: A Reproductive Toxicity Study. RRJ Pharm Pharm Sci. 2023;12:001 Copyright: © 2023 Ghelman R, et al. This is an open-access article distributed under the terms of the Creative Commons Attribution

ABSTRACT

Background: The use of antineoplastic drugs in pregnancy poses a huge safety challenge because of the risk of teratogenicity, mutagenicity and carcinogenicity. The rational use of the herbal medicine *Viscum Album* (VA) has shown promising results in several tumor lines as part of the strategy of immunotherapy and anti-angiogenesis in integrative oncology. The safety of intrauterine fetal exposure to VA is however unknown and can be further evidence for therapeutic doses in pregnant cancer patients.

Methods: 47 pregnant Wistar rats and 399 foetuses bred following exposure to VA were investigated. The rats were randomized into five groups. Control Group (CG) received no treatment and the Stress Group (SG) received daily vehicle subcutaneous injections alone in the same volume as the treatment groups from day zero until the twentieth day of pregnancy. There were three treatments groups: Therapeutic Dose Group (TG) received the Usual Therapeutic Dose (UTD) of 0.013 mg/kg BW; High Dose Group (HG) received 12.5 mg/kg BW and Very High dose Group (VHG) received 25 mg/kg BW, daily.

Keyword: *Viscum album*; Mistletoe; Reproductive toxicology; Cancer; integrative medicine; Phytotherapy; Traditional and complementary medicine; Safety; Pregnancy

License, which permits unrestricted use, distribution, and reproduction in any medium, provided the original author and source are credited.

Results: Weight gain was greater in the rats, placentas and fetuses in the TG and HG compared to SG. Histology of the placentas showed a greater inflammatory process in HG and VHG.

Conclusion: Since no cases of abortion, embryo toxicity, natimortality or teratogenicity were found in the fetuses and histology detected no lesions in the tissues evaluated, it is reasonable to conclude that this drug is safe for use in pregnant rats.

ABBREVIATIONS

CG: Control Group; GM-CSF: Granulocyte-Macrophage Colony-Stimulating Factor; HG: High dose Group; LD50: Median Lethal dose; ML: Mistletoe Lectins; QoL: Quality of Life; SG: Stress Group; TG: Therapeutic dose Group; VA: *Viscum Album* L; VAA: *Viscum Album* Agglutinins; VAE: *Viscum Album* Extract; VHG: Very High dose Group

INTRODUCTION

Cancer is the leading cause of death in women of reproductive age. During the last decades the incidence of cancer is increasing dramatically, with an incidence of 1 in 1,000 pregnancies and appears to be associated with the postponement of pregnancy and an early manifestation of cancer ^[1-5]. The incidence of pregnancy-associated breast cancer is increasing as women are delaying childbirth until later ^[6-9]. Recent data shows incidence of breast cancer during pregnancy as 1 in 3,000 to 10,000 birth deliveries, positioning these diagnosis as common as cervical uterine cancer ^[6-9]. Chemotherapy remains the cornerstone treatment for cancer. Although the drugs used in chemotherapy present a considerable carcinogenic risk to the pregnant woman as well as a teratogenicity risk to the fetus and a possibility of mutagenic effects on future generations, the extent of placental transfer varies considerably ^[4,10]. Considering the risks of toxicity in pregnancy, the search for new models of care based on whole medical systems, natural products and non-pharmacological therapeutic interventions has been increasingly addressed within the concept of integrative oncology to improve the quality of life and survival of these patients by integrating conventional therapy ^[11,12]. The search strategy for medicinal plants has resulted in the development and production of some anti-cancer agents widely used in oncology practice such as *Catharanthus roseus* (vincristine, vinblastine and vinorelbine), *Taxus brevifolia* (taxol and docetaxel), *Podophyllum peltatum* (etoposide and teniposide) and *Camptotheca acuminata* (topotecan) ^[13].

Of the integrative and complementary therapies used in oncology, extracts from the white-berry mistletoe (*Viscum album* L.), a hemi-parasitic plant belonging to the Santalaceae family, hemi parasites on a wide range of host trees in Europe, Asia and North Africa, have increasingly used in clinical practice ^[11,14-26].

The first meta-analysis performed in 1990 demonstrated the significant advantages of this drug in terms of overall survival and disease-free survival rates in cases of breast, lung, colorectal, stomach, uterine and ovarian tumors, and with respect to its efficacy in liver metastasis and its analgesic effect, which is mediated by endorphins ^[27,28]. Four years later, a second meta-analysis reported statistical significance only with respect to breast, lung and colorectal tumors ^[29-32]. Later, a large prospective study evaluated 10,226 patients and concluded that *Viscum Album* (VA) increased patients' survival time by 40% (p<0.001). The efficacy reported in that study corroborated the results of the meta-analysis performed in 1994 and once again included the uterus and stomach as sites that

Research & Reviews: Journal of Pharmacy and Pharmaceutical Sciences

could be beneficially treated with the drug ^[33]. A multicenter, retrospective cohort study conducted with 700 patients showed that a standard VAE represents a safe and effective co-adjuvant therapy for use following surgery for a primary breast tumor. This therapy results in a 4-6-fold reduction in side effects, consequently improving patients' well-being ^[34]. A systematic review of controlled clinical studies evaluating the effect of a VAE on the Quality of Life (QoL) of cancer patients showed that it was well tolerated. Moreover, it appears to improve QoL by reducing the incidence of the side effects experienced with conventional therapies (chemotherapy, radiotherapy). This has been demonstrated both in experimental trials and in routine daily use ^[35].

In a multicenter observational study was carried out in the Network Oncology in Germany, in the period between July 2003 and June 2013, with 2,805 patients received VA therapy (all forms of administration and 478 patients *via* I.V. infusion (10.2% of all cancer patients and 16.4% of VA patients). Lung cancer (23% of all) followed by pancreatic (18%), colorectal (17%), and breast (17%) cancer. In addition to VA, 77.5% patients received chemotherapy, 14.3% received immunotherapy, 13.1% hormonal therapy, 11.6% bisphosphonates and 6.3% signal transduction inhibitors, 78.3% had surgery and 34.1% radiation therapy ^[24]. A systematic review and meta-analysis on the survival of cancer patients treated with VA including eighty-two controlled studies indicate that adjuvant treatment can be associated with a better survival with most pronounced effects in cervical and less pronounced effects in lung cancer ^[36].

A systematic review and meta-analysis provide evidence that the *Viscum album* extracts produce a significant, medium-sized effect on QoL in cancer patients ^[37].

VA Extracts (VAE) is composed of a complex multi-component mixture with anticarcinogenic effects. The extracts contain various biologically active substances such as glycoproteins (lectins and VA chitin-binding agglutinin-VisalbCBA), polypeptides (viscotoxins), polysaccharides (arabinogalactans), thiols (glutathione), flavonoids (quercetin derivates) and triterpenes (oleanolic acid, ursolic acid and betulinic acid) ^[17,38.45]. The principal active components are the three mistletoe lectins (ML I, II, III), the isoforms of viscotoxins (A1-3, B, C1, 1-PS, U-PS) and the polysaccharide fractions ^[17,43,46-51].

Surface glycoconjugates of normal and transformed blood cells are commonly characterized by plant lectins to infer physiological significance of protein-carbohydrate interactions on cancer cells. When mannose- and galactosebinding lectins from several plants and from human serum/placenta were compared, binding of *Viscum Album Agglutinin* (VAA) to peripheral blood T-helper cells was found to be significantly higher ^[52]. In addition to its role in the inductions of apoptosis and immune modulation, some *in vivo* studies have highlighted an anti-angiogenic effect on endothelial cells. Comparing 24 different plant lectins to characterize glycoconjugate expression during the development of 13 to 21-day-old rat embryos, the affinity of VAA increased as the endothelial cells matured ^[53-57]. The median lethal dose (LD50) of VAE in rats is 378 mg/kg of body weight. The stimulation of immune system in Wistar rats has been established as 1.0 mg of ML⁻¹/kg as daily dose ^[58].

The therapeutic dose of VAE to induce cytotoxicity in human neoplastic cells (Iscador® Q 10 mg/mL) is 0.143 mg/kg BW or 54 mg of lectins/kg BW, corresponding to 0.05% and 0.26% of the LD50 for rats, respectively ^[21]. Safety with this dose is outstanding. Cytogenetic studies conducted with VA *in vitro* have reported negative effects with respect to mutagenicity for amniotic fluid cells, which serves as further evidence of the reliability of this drug ^[59–62]. Despite some authors' recommendation not to use VAE during pregnancy, there is no scientific evidence of teratogenicity and/or reproductive toxicity with VA ^[63]. Recently, some preclinical investigations showed that VAE is clearly non-genotoxic and exerts no relevant toxic effects on reproduction *in vivo* ^[64–66]. The objective of the present

study was to gather further evidence of the safety of VAE in pregnancy by evaluating its side effects on pregnant female albino rats and their fetuses.

MATERIALS AND METHODS

Female Wistar rats (Rattus norvegicus albinus) of the EPM-1 variant, weighing approximately 215 g each, were obtained from the Center for the Development of Experimental Models, Federal University of São Paulo (UNIFESP). The study was approved by the local Animal Care Committee and all experiments were performed according to the Guide to the Care and Use of Experimental Animals published by the Canadian Council on Animal Care in Science and the Guide for the Care and Use of Laboratory Animals ^[67,68].

Forty-seven animal and the 399 fetuses resulting from their pregnancies were evaluated in this study. The animals were given free access to food and water. After mating, pregnancy was diagnosed from the detection of spermatozoids in vaginal smears, thus defining day zero ^[69]. The pregnant rats were randomly divided into five groups. The Control Group (CG) received no medication and the Stress Group (SG) received the drug vehicle (1 mL of saline solution (0.9% NaCl) administered Subcutaneously (SC) into the posterior cervical region. The experimental groups, consisting of Therapeutic dose Group (TG), the High Dose Group (HG) and the Very High dose Group (VHG), received *Viscum album* Qu 5 mg special (Iscador AG, Arlesheim, Switzerland) diluted in 1 mL of vehicle at the doses of 0.013, 12.5 and 25 mg/kg BW/day, respectively, also administered SC into the posterior cervical region. The drug was given from the 1st to the 20th days of pregnancy and corresponded to 0.98, 937 and 1875 mg of lectin II/kg BW, respectively, or 1, 961 and 1,923 times the usual therapeutic dose, respectively. The very high dose correspond to 6.6% of the LD50.

The rats were weighed on the 7th, 14th and 20th days of pregnancy and the increase in body weight was recorded as a percentage. When the pregnancies reached full term, all the rats were anesthetized using mixture of zylazine (20 mg/kg) and ketamine (100 mg/kg), administered intraperitoneally, after which laparotomy and hysterectomy were performed. The following parameters were recorded: ovum implantations, ovum reabsorptions, number of live and dead fetuses, fetal and placental weigh and morphologies. The heart and thymus from 50 fetuses (10 from each group) were weighed and submitted to histology. After the thymus was extracted, an in situ mesoscopic study was carried out on the heart. The great vessels and the cardiac septa, valves and chambers were evaluated in accordance with blood flow. Of the 399 fetuses, 384 were examined using the technique first described by Wilson and modified by us [70]. In brief, a median sagittal section was made along the body of the fetuses extending from the oral cavity to the tail, which permitted detailed evaluation of the entire central nervous system without interruption, beginning at the brainstem and extending up to the caudal extremity of the spinal cord [71]. The internal structures located in a linear cranial-caudal sequence, were also inspected with respect to their syntopy: trachea, esophagus, lungs, pleura, pericardia, diaphragm, liver, stomach, small and large bowels, kidneys, adrenal gland, bladder, gonads and great vessels. Sections of ten (two per group) of the five fetal organs (liver, kidneys, heart, brain and thymus) were stained with hematoxylin and eosin for histologic evaluation. In addition, five placentas were studies (one per group). A set of ten thymuses (two per group) was submitted to immunohistochemistry to evaluate the expression of CD57 (Natural Killer (NK) cell marker) using light microscopy, with 400 × magnification. Data were expressed as mean ± Standard Deviation (SD). Anova and Kruskal-Wallis multiple comparison tests were used for the statistical analyses. The chi-square test was used to compare macroscopic alterations between groups. Significance was considered when p<0.05.

RESULTS

No maternal deaths occurred in any animal group. As there was a significant difference between the groups with respect to the weight of the rats (p=0.011), the percentage weight increase from baseline was calculated at the 7th, 14th and 20th days and compared between the groups (Figure 1).

Figure 1. Weight gain on the 7th, 14th and 20th day of pregnancy in rats according to the study group. Note: (**■**) CG; (**■**) SG; (**■**) TG; (**■**) HG; (**■**) VHG

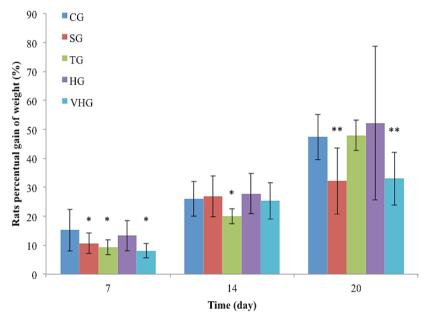

The graph in Figure 1 shows the mean percentage weight gain in the rats at the 7th, 14th and 20th days for the animals in the different study groups.

As expected, significant differences were found when weight gain at the 7th, 14th and 20th days was compared with baseline weight (p<0.05), considering each period individually, weight gain was greater in the CG and in HG compared to the other groups (Table 1).

	Δ% day 7	Δ% day 14	Δ% day 20
	Mean ± SD	Mean ± SD	Mean ± SD
Group	Median	Median	Median
	Min./Max.	Min./Max.	Min./Max.
	15.2 ± 7.2	26.0 ± 6.0	47.3 ± 7.8
CG n=10	14.5	24.3	46.4
	5.7/33.2	18.7/36.6	38.3/61.1
	10.7 ± 3.5	26.8 ± 7.0	32.1 ± 11.4
SG n=9	10.2	26.8	32.7
	5.3/15.5	16.4/37.2	17.1/46.7
	9.3 ± 2.6	20.0 ± 2.6	47.9 ± 5.3
TG n=11	9.1	19.9	48.5
	4.4/13.6	16.0/25.0	36.8/55.1

Table 1. Statistics of rats' weight at the 7th, 14th and 20th days according to the study group.

Research & Reviews: Journal of Pharmacy and Pharmaceutical Sciences

	13.3 ± 5.2	27.8 ± 6.9	52.1 ± 26.5	
HG n=9	11.6	27.8	53.4	
	4.5/21.3	14.9/37.0	6.8/109.0	
VHG n=8	8.1 ± 2.5	25.3 ± 6.3	33.0 ± 9.1	
	8.8	26.4	33.2	
	3.4/10.3	15.7/34.7	12.6/42.6	
Note: Δ% day 7: p	=0.011* CG ≠ SG; CG ≠ TG; C	G ≠ VHG; HG ≠ VHG; ∆% day 1	L4: p=0.037* CG ≠ TG; SG ≠	
TG; TG ≠ HG; ∆% c	lay 20: p=0.008* CG ≠ SG; C0	G ≠ VHG; SG ≠ TG; SG ≠ HG; TG	G ≠ VHG; HG ≠ VHG	

Nevertheless, over the 14-day period, the increase in weight was greater in the SG, a gain that was similar to that recorded in the CG and HG groups. Over the 20 days of pregnancy, the weight gain was smallest in the SG and VHG groups, with no statistically significant differences between these groups.

Of the 399 fetuses born to the rats in this study, 96.24% (n=384) were examined using the modified Wilson technique. Only one abnormality, a case of hydrops fetalis, was found in the TG. Since this case represents 0.26% of the sample, being the only fetal abnormality found in the study, it is impossible to establish any correlation with the drug tested. No miscarriages or reabsorptions occurred. A statistically significant difference was found when the number of fetuses per pregnancy was compared between the groups (p=0.018). The multiple comparison tests showed that the greatest number of fetuses was found in the CG, with a mean of 11.2 fetuses per pregnancy compared to 6.8 in the SG and 6.5 in the VHG, these differences being statistically significant. There was no statistically significant difference between the SG and VHG groups, which would appear to refute any correlation with the drug (Table 1). With respect to fetal weight, the present data show a statistically significant difference between the groups (p<0.001). The lowest mean fetal weight was found in the HG (Table 2).

Mean fetal weight	CG	SG	TG	HG	VHG
Mean weight (g)	4.20	4.08	4.17	3.63	4.14
Mean number of fetuses per pregnancy	11.20	6.80	8.70	8.70	6.50
Corrected fetal weight (g)	4.70	3.08	3.30	3.51	3.36

However, it is known that an inverse correlation may exist between the number of fetuses per pregnancy and fetal weight. Therefore, mean fetal weight was corrected by calculating the mean number of fetuses per pregnancy. The highest mean corrected fetal weight was in the CG (4.7 g), followed by the SG and TG groups, with 3.08 g and 3.30 g respectively.

Analysis of placental weight showed a statistically significant difference between the groups (p<0.001) (Table 3). The multiple comparison tests showed the highest mean placental weight to be in the CG followed by the TG. A

Research & Reviews: Journal of Pharmacy and Pharmaceutical Sciences

statistically significant difference was found between these two groups and the HG, the group with the lowest mean placental weight. Table 3 shows the mean placental weight recorded in the different groups following correction using the same principle that was applied to fetal weight. Following correction, the mean placental weight of 0.60 g found in the HG is higher than that found for the TG and VHG groups, which are similar, with 0.55 and 0.54 g respectively. Placental weight remained lowest in the SG (0.49 g) (Table 3).

Mean placental weight	CG	SG	TG	HG	VHG
Mean weight (g)	0.79	0.66	0.69	0.62	0.66
Mean number of fetuses per pregnancy	11.20	6.80	8.70	8.70	6.50
Corrected placental weight (g)	0.89	0.49	0.55	0.60	0.54

Table 3. Mean placental weight (g), corrected in accordance with the mean number of fetuses per pregnancy.

No abnormalities or malformations were found in any of the 50 hearts evaluated by dissection. Light microscopy carried out on the five fetal organs (liver, kidney, heart, brain and thymus) failed to reveal any morphological alterations. The weight of the thymus, evaluated in 10 fetuses from each group, showed no statistically significant differences between the groups (p=0.397).

There was an increase of 23.1% in the number of CD57-positive lymphocytes (NK) in the TG compared to the other groups: 7.1% (VHG), 10.7% (SG), 11.1% (CG) and 12.5% (HG). However, the differences between the groups were not statistically significant (p=0.350).

External examination of the discoid placenta showed a macroscopic pattern of fibrin at the edges that was restricted to the eight animals in the VHG (Figure 2).

Figure 2. Image of three fetuses from the Very High Dose Group (VHG). Note: the discoid placentas and the altered color of the edges of the placenta (arrow)

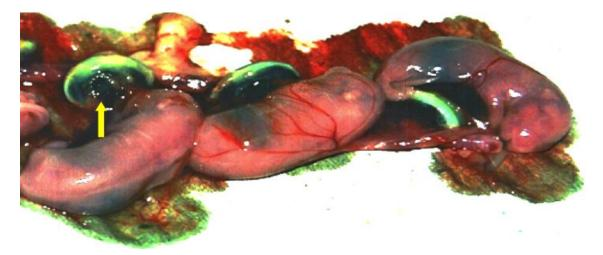

These modifications suggest the presence of a more intense inflammatory event in this group. Taking into consideration the known histology of the rat placenta, microscopic evaluation revealed seven abnormalities in the HG and VHG groups on the 20th day of pregnancy. These abnormalities consisted of: 1) thickening of the external zone; 2) an increase in the uterine sinus; 3) leukocyte infiltration; 4) large vacuoles; 5) presence of fibrin in the external surface; 6) predominance of a mononuclear morphology in vesicular cells; and 7) fewer plasmodia. The

Research & Reviews: Journal of Pharmacy and Pharmaceutical Sciences e

first are associated with inflammation, while the final two concern placental immaturity. While the first three alterations were more severe in the VHG, the final three occurred exclusively in this group (Figure 3).

Figure 3. Histology of placenta in the VHG. Note the presence of large Vacuole Cells (VC), plasmodia giant cells (PGC), Mononuclear Vesicular Cells (MVC) and Leukocyte Infiltration (LI) of the External Zone (EZ), covered by Fibrin (F). Hematoxylin-eosin staining. (Magnification 40X in photography a and 100X in photography b).

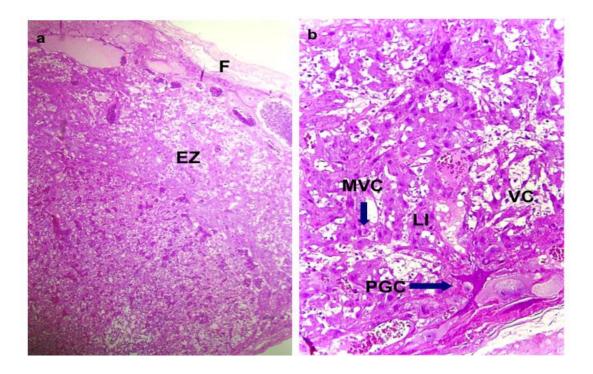

DISCUSSION

The poorest weight gain at the end of pregnancy in the SG clearly highlights the stimulus effect. Although all the groups treated with the drug received the same stress stimulus, the groups treated with therapeutic doses and high doses presented a compensatory behavior at the end of the pregnancy in relation to weight gain, achieving the same increase in weight as that recorded in the CG. This effect can be explained by the inflammatory Th1 pattern shared by both groups and which would induce an overall increased blood flow to organs and tissues, particularly to the placenta and fetuses. On the other hand, in the animals in the group receiving the maximum dose (VHG), whose weight did not differ from that of the animals in the SG, no such compensatory benefits was found, most likely due to cytotoxicity and the anti-angiogenic effect of VA.

To evaluate fetal and placental weight, the two variables-the effect of the drug and the mean number of fetuses per pregnancy-had to be separated. As shown in Tables 1 and 2, these results are coherent. From these data, it is feasible to infer that the lower mean placental and fetal weight found in the HG were a consequence of the greater mean number of fetuses per pregnancy in this group.

Despite data form literature showing a two-fold increase in the weight of the thymus due to the proliferation of cortical thymocytes in adult rats, the present data failed to find any differences in the weight of prenatal thymus ^{[59,72,73].} These findings suggest that during the prenatal development of the thymus, the effect of VA on the proliferative response of thymocytes was not significant. Nevertheless, the two-fold increase in the population of NK

cells with the therapeutic dose (23.1% compared to 7.1-12.5% in the other groups) agrees with data in the literature ^{[59,72,73].} The lack of statistically significance results was due to the few CD57-positive cells, which may be related to the reduced differentiation rate in this phase of development.

Histologic examination of the five fetal organs failed to show any signs of toxicity at any of the drug doses tested. Histology of the placenta showed that the inflammation provoked by mistletoe lectin may be responsible for the abnormalities found. The reported binding of VAA to human serum/placenta and its affinity to amniotic fluid cells partially explains the present findings ^{[52,59,64].} The presence of large vacuolated cells, particularly in the VHG, indicates cytotoxicity associated with the inflammatory process in a dose-dependent manner. The mononuclear rather than binuclear morphology of the vesicular cells, together with the reduced number of giant plasmodia at the end of pregnancy, suggests that in the VHG the drug provoked a slight delay in placental maturity mediated by apoptosis and the anti-angiogenic effect of the MLs.

Previous preclinical studies reporting a lack of mutagenic and carcinogenic risks, together with the *in vivo* results of the present study, suggest that it may be safe to use VA in therapeutic doses in pregnant cancer patients.

CONCLUSION

The local inflammatory process in the placentas of Wistar rats subjected to daily subcutaneous high doses (961 times and 1,923 times the usual therapeutic dose) of *Viscum album* Qu 5 mg special (VA) point to a pattern of dose-dependent affinity with the placenta. The absence of signs of teratogenia, macroscopic embryotoxia, or any microscopic changes in fetal liver, kidney, heart, brain and thymus tissues in all groups, in addition to the finding of weight gain in pregnant rats, fetuses and placentas after daily use of therapeutic and high therapeutic doses compared com stress group, allows VA to be considered a safe drug in Wistar rats even when administered at high doses during pregnancy. The finding of increased NK lymphocyte numbers in the fetal thymus at the usual therapeutic dose suggests a potential immunomodulatory effect in fetal medicine.

DECLARATIONS

Ethics approval and consent to participate

Not applicable.

Consent for publication

Not applicable.

Availability of data and materials

The datasets used and/or analyzed during the current study are available from the corresponding author on reasonable request.

Competing interests

The authors confirm that there are no conflicts of interest associated with this publication.

Funding

Not applicable.

Author's contributions

LKJ, MUN, RG and MCSPC were responsible for the overall study design and concept; RG was responsible for writing the manuscript under the supervision of JKH and MUN; MMSI for supervision in the macroscopic analysis of fetal hearts; MJS for supervision in the histological analysis of fetal tissues; MMSI, MJS, LKJ and MUN for the

interpretation and discussion of results; JVCB for critical revision of the article. All authors read, reviewed and contributed to the final manuscript.

Acknowledgement

The authors would like to express their gratitude to Isadora AG and Weleda AG Laboratory for supplying the standardized extract of the phytopharmaceutical used in the study, as a donation organized by Dr. Jose Roberto Lazzarini.

REFERENCES

- 1. Basta P, et al. Cancer treatment in pregnant women. Contemp Oncol. 2015;19:354-360.
- 2. Andersson TM, et al. Cancer during pregnancy and the postpartum period: a population-based study. Cancer. 2015;121:2072-2077.
- 3. Torre LA, et al. Global cancer incidence and mortality rates and trends-an update. Cancer Epidemiol Biomarkers Prev. 2016;25:16-27.
- 4. Garofalo S, et al. Perinatal outcome in pregnant women with cancer: are there any effects of chemotherapy? Eur J Cancer Care (Engl). 2017;26.
- 5. Hepner A, et al. Cancer during pregnancy: The oncologist overview. World J Oncol. 2019;10:28-34.
- 6. Asgeirsson KS. Pregnancy-associated breast cancer. Acta Obstet Gynecol Scand. 2011;90:158-I66.
- 7. Amant F, et al. Breast cancer in pregnancy. Lancet. 2012;379:570-579.
- 8. Shao C, et al. Prognosis of pregnancy-associated breast cancer: a meta-analysis. BMC Cancer. 2020;20:746.
- 9. Johansson ALV, et al. Epidemiology of pregnancy-associated breast cancer. Adv Exp Med Biol. 2020;1252:75-79.
- 10. Vandenbroucke T, et al. Effects of cancer treatment during pregnancy on fetal and child development. Lancet Child Adolesc Health. 2017;1:302-310.
- 11. Witt CM, et al. A Comprehensive Definition for Integrative Oncology. J Natl Cancer Inst Monogr. 2017;3-8.
- 12. Mao JJ, et al. Integrative oncology: Addressing the global challenges of cancer prevention and treatment. CA Cancer J Clin. 2022;72:144-164.
- 13. Kooti W, et al. Effective medicinal plant in cancer treatment, part 2: Review study. J Evid Based Complementary Altern Med. 2017;22:982-995.
- 14. Gardin NE. Immunological response to mistletoe (Viscum album L.) in cancer patients: a four-case series. Phyther Res. 2009;23:407-11.
- 15. Steele ML, et al. Use and safety of intratumoral application of european mistletoe (Viscum album L) Preparations in Oncology. Integr Cancer Ther. 2015;14:140-148.
- 16. Evans M, et al. Cancer patients' experiences of using mistletoe (Viscum album): A gualitative systematic review and synthesis. J Altern Complement Med. 2016;22:134-144.
- 17. Singh BN, et al. European Viscum album: a potent phytotherapeutic agent with multifarious phytochemicals, pharmacological properties and clinical evidence. RSC Adv. 2016;6:23837-23857.
- 18. Reynel M, et al. Intralesional and subcutaneous application of Viscum album L. (European mistletoe) extract in cervical carcinoma in situ. Medicine (Baltimore). 2018;97:13420.
- 19. Kienle GS, et al. Viscum album L. extracts in breast and gynaecological cancers: a systematic review of clinical and preclinical research. J Exp Clin Cancer Res. 2009;28:79.

- 20. Ostermann T, et al. Survival of cancer patients treated with mistletoe extract (Iscador): a systematic literature review. BMC Cancer. 2009;9:1-9.
- 21. Kienle GS, et al. Safety of higher dosages of *Viscum album* L. in animals and humans systematic review of immune changes and safety parameters. BMC Complement Altern Med. 2011;11:1-15.
- 22. Tröger W, et al. *Viscum album* [L.] extract therapy in patients with locally advanced or metastatic pancreatic cancer: A randomised clinical trial on overall survival. Eur J Cancer. 2013;49:3788-3797.
- 23. Marvibaigi M, et al. Preclinical and clinical effects of mistletoe against breast cancer. Biomed Res Int. 2014;2014:1-15.
- 24. Steele ML, et al. Safety of intravenous application of mistletoe (*Viscum album* L.) preparations in oncology: An observational study. Evidence-Based Complement Altern Med. 2014;2014:1-10.
- 25. Ramm H. Mistletoe through cultural and medical history: The all-healing plant proves to be a cancerspecific remedy. Transl Res Biomed Basel. 2015;4:1-10.
- 26. Von Schoen-Angerer T, et al. High-Dose *viscum album* extracts treatment in the prevention of recurrent bladder cancer: A retrospective case series. Perm J. 2015;19:76-83.
- 27. Salzer G, et al. Rezidivprophylaxe bei operierten bronchuskarzinompatienten mit dem mistelpräparat iscador®-ergebnisse eines klinischen versuchs aus den jahren 1969–1971. Onkologie. 1978;1:264-267.
- Keine H. Clinical studies on mistletoe therapy for cancerous diseases, review. Therapeuticon. 1989;3:347-353.
- 29. Salzer G. Bericht über eine unkonventionelle adjuvante Therapie. In Das Bronchuskarzinome heute.1980.
- 30. Salzer G, et al. Adjuvant iscador-behandlung nach operiertem magenkarzinom. Ergebnisse einer randomisierten studie. Krebsgeschehen. 1983;15:106-110.
- 31. Douwes RF, et al. Behandlung des fortgeschrittenen kolorektalen Karzinoms. Deutsche Zeitschrift für Onkologie. 1988;20:63-67.
- 32. Kleijnen J, et al. Mistletoe treatment for cancer review of controlled trials in humans. Phytomedicine. 1994;1:255-260.
- 33. Grossarth-Maticek R, et al. Use of iscador, an extract of european mistletoe (*viscum album*), in cancer treatment: prospective nonrandomized and randomized matched-pair studies nested within a cohort study. Altern Ther Health Med. 2001;7:57-78.
- 34. Bock PR, et al. Efficacy and safety of the standardized mistletoe extract (lscador) in the postsurgical therapy of patients with primary breast carcinoma: a multicenter, controlled, retrospective cohort study according to good epidemiological practice (GEP) guidelines. J Cancer Res Clin Oncol. 2002;128:173.
- 35. Kienle GS, et al. Influence of *viscum album* L (European Mistletoe) extracts on quality of life in cancer patients: A systematic review of controlled clinical studies. Integr Cancer Ther. 2010;9:142-157.
- Ostermann T, et al. A systematic review and meta-analysis on the survival of cancer patients treated with a fermented viscum album L. extract (Iscador): An update of findings. Complement Med Res. 2020;27:260-271.
- 37. Loef M, et al. Quality of life in cancer patients treated with mistletoe: a systematic review and metaanalysis. BMC complement med ther. 2020;20:227.
- 38. Luczkiewicz M, et al. Comparative analysis of phenolic acids in mistletoe plants from various hosts. Acta Pol Pharm. 2001;58:373-379.

- 39. Urech K, et al. Viscotoxins, mistletoe lectins and their isoforms in mistletoe (*Viscum album* L.) extracts iscador. Arzneimittelforschung. 2006;56:428-434.
- 40. Jäger S, et al. Solubility studies of oleanolic acid and betulinic acid in aqueous solutions and plant extracts of *viscum album* L. Planta Med. 2007;73:157-162.
- 41. Vicaş SI, et al. HPLC fingerprint of bioactive compounds and antioxidant activities of *Viscum album* from different host trees. Not Bot Horti Agrobot Cluj-Napoca. 2011;39:48-57.
- Kuonen R, et al. Effects of lipophilic extract of *Viscum album* L. and Oleanolic Acid on migratory activity of NIH/3T3 fibroblasts and on HaCat keratinocytes. Evidence-Based Complement Altern Med. 2013;2013:1-7.
- 43. Nazaruk J, et al. Phytochemical profile and therapeutic potential of *Viscum album* L. Nat Prod Res. 2015;30:373-85.
- 44. Urech K, et al. Chemical constituintes of *Viscum album* L.: Implications for the pharmaceutical preparation of mistletoe. Transl Res Biomed. 2015;4:11-23.
- 45. Melo MNDO, et al. Phenolic compounds from *Viscum album* tinctures enhanced antitumor activity in melanoma murine cancer cells. Saudi Pharm J. 2018;26:311-322.
- 46. Franz H, et al. Isolation and properties of three lectins from mistletoe (*Viscum album* L.). Biochem J. 1981;195:481-484.
- 47. Jordan E, et al. Structure and properties of polysaccharides from *Viscum album* (L). Oncology. 1986;43:8-15.
- 48. Schaller G, et al. Viscotoxin composition of the three European subspecies of *Viscum album*. Planta Med. 1998;64:677-678.
- 49. Büssing A. Mistletoe the genus Viscum. Harwood Academic Publishers; 2000.
- 50. Urech K, et al. Viscotoxins, mistletoe lectins and their isoforms in mistletoe (*Viscum album* L.) extracts iscador. Arzneimittelforschung. 2006;56:428-434.
- 51. Bar-Sela G. White-Berry mistletoe (*Viscum album* L.) as complementary treatment in cancer: does it help?. Eur J Integr Med. 2011;3:55-62.
- 52. Mann KK, et al. Phenotype-associated lectin-binding profiles of normal and transformed blood cells: a comparative analysis of mannose- and galactose-binding lectins from plants and human serum/placenta. Eur J Cell Biol. 1994;65:145-151.
- 53. Zschäbitz A, et al. Characterization of glycoconjugate expression during development of Meckel's cartilage in the rat. Anat Embryol. 1995;191:47-59.
- 54. Heiny B, et al. Correlation of immune cell activities and beta-endorphin release in breast carcinoma patients treated with galactose-specific lectin standardized mistletoe extract. Anticancer Res. 1998;18:583-586.
- 55. Bergers G, et al. Effects of angiogenesis inhibitors on multistage carcinogenesis in mice. Sci. 1999;284:808-812.
- 56. Park W-B, et al. Inhibition of tumor growth and metastasis by Korean mistletoe lectin is associated with apoptosis and antiangiogenesis. Cancer Biother Radiopharm. 2001;16:439-447.
- 57. Huyen JPDV, et al. Induction of apoptosis of endothelial cells by *Viscum album*: a role for anti-tumoral properties of mistletoe lectins. Mol Med. 2002;8:600-606.

- 58. Braedel-Ruoff S. Immunomodulatory effects of *Viscum album* extracts on natural killer cells: review of clinical trials. Forsch Komplementmed. 2010;17:63-73.
- Rentea R, et al. Biologic properties of iscador: a Viscum album preparation I. hyperplasia of the thymic cortex and accelerated regeneration of hematopoietic cells following X-irradiation. Lab Invest. 1981;44:43-48.
- 60. Bussing A, et al. Effect of *Viscum album* L. on rapidly proliferating amniotic fluid cells. Sister chromatid exchange frequency and proliferation index. Arzneimittel-Forschung. 1995;45:81-83.
- 61. Hajto T, et al. Effect of a recombinant lectin, *Viscum album* agglutinin on the secretion of interleukin-12 in cultured human peripheral blood mononuclear cells and on NK-cell-mediated cytotoxicity of rat splenocytes *in vitro* and *in vivo*. Nat Immun. 1998;16:34–46.
- 62. Maier G, et al. Absence of tumor growth stimulation in a panel of 16 human tumor cell lines by mistletoe extracts *in vitro*. Anticancer Drugs. 2002;13:373-379.
- 63. Kast A, et al. Helixor–mistletoe preparation for cancer therapy. Documentation no. 19. Schweiz Rundsch Med Prax. 1990;79:291-295.
- 64. Büssing A, et al. Effects of *Viscum album* L. on cyclophosphamide-treated peripheral blood mononuclear cells *in vitro*: sister chromatid exchanges and activation/proliferation marker expression. Cancer Lett. 1995;94:199-205.
- 65. Mengs U, et al. Genotoxicity testing of an aqueous mistletoe extract *in vitro*. Arzneimittel-Forschung. 1997;47:316-319.
- 66. Maldacker J. Preclinical Investigations With Mistletoe (*Viscum Album* L.) Extract Iscador. Arzneimittelforschung. 2006;56:497-507.
- 67. Olfert ED, et al. Guide to the care and use of experimental animals. Canadian Council on Animal Care. Ottawa: 1993.
- National research council. Guide for the care and use of laboratory animals. Natl Acad Press. Washington. 1985.
- 69. Hamilton JB, et al. The effect of male hormone substances upon birth and prenatal development in the rat. Anat Rec. 1938;70:433-440.
- 70. Wilson JG. Methods for administering agents and detecting malformations in experimental animals. In Teratology: Principles and techniques. Teratology: principles and techniques. 1965:262-277.
- 71. Barrow MV, et al. A rapid method for detecting malformations in rat fetuses. J Morphol. 1969;127:291-305.
- 72. Nienhaus J, et al. Thymus stimulation and cancer prophylaxis by *Viscum* proteins. Experientia. 1970;26:523–525.
- 73. Bloksma N, et al. Stimulation of humoral and cellular immunity by *Viscum* preparations. Planta Med. 1982;46:221-227.